## Mushroom-like costal exostosis as a result of an incisional biopsy

Christophoros Kotoulas MD, PhD, FETCS, FCCP Ioannis Panagiotou MD The patient underwent incisional biopsy of a second rib osteochondroma. A year later, he presented with a left supraclavicular palpable mass (Figure 1). The excisional biopsy of the mass, including part of the first rib, through an axillary incision, showed an exostosis-recurrence of the osteochondroma, as a result of the original incisional biopsy (Figure 2).

Cardiothoracic Surgery Department, 401 General Military Hospital of Athens

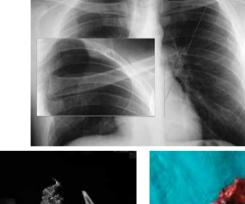

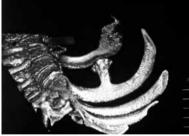

**FIGURE 1.** Chest CT scan (3-D reconstruction) showing mushroomlike exostosis of the second rib and an imprint on the lower part of the first rib.

**FIGURE 2.** Resected first and second ribs, with the exostosis. The resection was at disease-free margins.

## Correspondence to:

Christophoros Kotoulas MD, PhD, FETCS, FCCP Kifissias Ave 38, Athens, GR-11526, Greece Tel. 0030 210 7782220 Fax. 0030 210 7772329 E-mail: info@kotoulas.com URL: http://www.kotoulas.com